Received/Recebido 2021/01/22

Accepted/Aceite 2021/02/08

Published/Publicado 2021/09/30

CASE REPORT

Carcinoma Cuniculatum with Bone Invasion Mimicking a Viral Wart

Carcinoma Cuniculatum com Invasão Óssea Mimetizando Verruga Viral

Isabela Alves Guerra^{1*} ¹, Hisabella Lorena Porto Simões¹, ¹, Marcella Amaral Horta Barbosa Vieira², Maria Christina Marques Nogueira Castañon³ ¹Residente de Dermatologia / Resident of Dermatology in Federal University of Juiz de Fora Teaching Hospital — Juiz de Fora, Brazil. ²Dermatologist in private clinic, Lana's Clinic — Juiz de Fora, Brazil.

³Professor titular e pesquisador / Full professor and Reseacher in Institute of Biological Sciences of the Federal University of Juiz de Fora – Juiz de Fora, Brazil

ABSTRACT – Carcinoma cuniculatum is a rare variant of low-grade and well-differentiated squamous cell carcinoma. It is a locally invasive tumor, although it has low metastatic potential. It was originally described in the plantar region but may exceptionally appear in other locations. It predominates in middle-aged men and presents clinically as an exophytic, solitary, painful tumor, with insidious growth. Histologically, this tumor simulates a variety of benign dermatoses and may require several biopsies for the correct diagnosis. It is often misdiagnosed as a viral wart, due to the clinical similarity and the indolent course. The treatment of choice is surgical excision due to the high risk of recurrence and locally aggressive behavior. Amputation can be performed in cases of deep tissue invasion. We present a case of carcinoma cuniculatum in which the late diagnosis favored the invasion of the underlying bone, resulting in amputation of the affected finger.

KEYWORDS – Carcinoma, Squamous Cell; Carcinoma, Verrucous; Neoplasm Invasiveness; Warts.

RESUMO – Carcinoma cuniculatum é uma variante rara de carcinoma epidermoide de baixo grau e bem diferenciado. Trata-se de tumor localmente invasivo, embora possua baixo potencial metastático. Originalmente descrito na região plantar pode excepcionalmente surgir noutras localizações. Predomina em homens de meia-idade e se apresenta clinicamente como tumor exofítico, solitário, doloroso, com crescimento insidioso. Histologicamente, este tumor simula uma variedade de dermatoses benignas, podendo exigir várias biópsias para o correto diagnóstico. Com frequência, é diagnosticado erroneamente como verruga viral, devido à semelhança clínica e ao curso indolente. O tratamento de escolha é a excisão cirúrgica pelo alto risco de recorrência e comportamento localmente agressivo. A amputação pode ser realizada em casos de invasão de tecidos profundos. Apresentamos um caso de carcinoma cuniculatum em que o diagnóstico tardio favoreceu a invasão do osso subjacente, resultando na amputação do quirodáctilo acometido.

PALAVRAS-CHAVE - Carcinoma de Células Escamosas; Invasividade Neoplásica; Verrugas.

INTRODUCTION

Carcinoma cuniculatum is a rare variant of verrucous carcinoma, described by Aird *et al*, in 1954. It is an indolent form of well-differentiated squamous cell carcinoma with a low grade malignancy. The tumor rarely metastasizes but it can slowly and progressively invade deeper tissues.¹ It was originally described as a verrucous carcinoma of the soles, but, exceptionally, it can arise in other parts of the skin.² Clinically, it presents as an exophytic lesion that can mimic several benign dermatoses, therefore with a frequent delay of months to years before the correct diagnosis.³ We report a case of carcinoma cuniculatum with atypical location and bone involvement, whose initial clinical and histopathological diagnosis was of common wart.

CASE REPORT

A 71-year-old male, Fitzpatrick skin type III, agricultural worker, hypertensive and with a previous history of basal cell carcinoma,

presented with a painful warty lesion in the fourth left finger that was progressively growing for 1 year. Dermatological examination revealed a crateriform nodule with erythematous and infiltrated edges affecting the dorsal surface of the medial phalanx, with exudate drainage (Fig. 1A). No axillary lymph nodes were found on palpation. Cutaneous biopsy, performed in another hospital, was consistent with viral wart. Imiquimod applied 3 times a week, for 12 weeks, induced partial lesion regression (Fig. 1B). Radiography of the affected finger did not show particularities. Raising the hypothesis of squamous cell carcinoma, a new biopsy was compatible with keratoacanthoma in a regressive stage. Human papillomavirus typing was not performed due to unavailability in our hospital. Fungal culture was negative. Because of lesion extension and histopathological reports compatible with benignity, it was decided to try chemical destruction before a surgical approach. So, 3 applications of trichloroacetic acid 90% were accomplished, with lesional reduction (Fig. 1C). However, he maintained intense local pain. After this treatment, a third biopsy was performed to check for lesion persistence, showing hyper- and parakeratosis, keratinocytes with karyomegaly, hyperchromasia and perinuclear halo, coarse keratohyaline

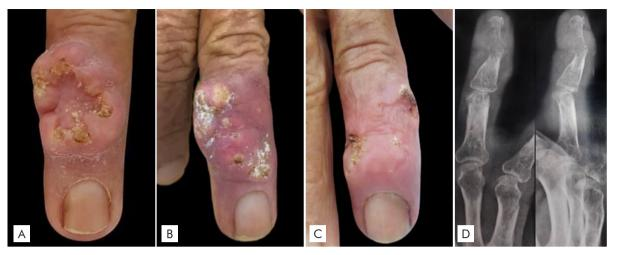

Figura 1 - (A) Crateriform vegetating lesion in the medial phalanx of the 4th left finger; (B) After 12 weeks of using Imiquimod; (C) After 3 applications of trichloroacetic acid 90%; (D) Radiograph of the affected finger showing erosion in medial and distal phalanges.

granules in the upper layers, dermal papillomatosis, capillary ectasia in the papillary dermis, suggesting the diagnosis of wart viral again, without morphological evidence of malignancy. A new radiography showed erosion in the medial and distal phalanges (Fig. 1D). Patient sought assistance from an orthopedist, who amputated the affected finger based on radiographic findings. Anatomopathological examination of the surgical specimen showed a well-differentiated squamous cell carcinoma, infiltrating deep planes, with bone destruction, with 2.8 x 2.1 cm and free surgical margins (Fig. 3-5). Staging was performed with chest radiography and abdominal ultrasound which were normal. As lymph node chains are clinically free and no evidence for metastases, the tumor was staged pT4, cN0, cM0. No signs of tumor recurrence have been noted after 12 months of follow-up.

DISCUSSION

Verrucous carcinoma, first described by Ackerman in 1948, is distinguished into three different subtypes according to its location: the

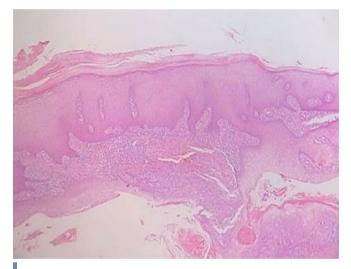

Figure 3 - Neoplastic proliferation of well-differentiated epithelial cells invading the reticular dermis (HE 100x).

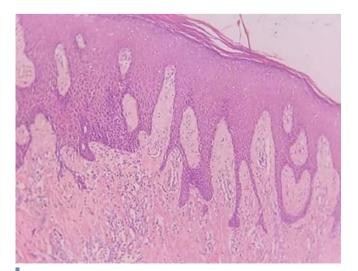

Figure 2 - Superficial biopsy showing epidermal hyperplasia simulating pseudoepitheliomatous hyperplasia (HE 100x).

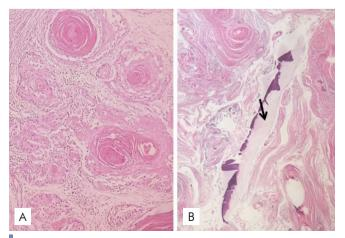

Figure 4 - (A) Well-differentiated squamous cell carcinoma infiltrating deep dermis; (B) Remnant of bone tissue destroyed by the neoplasm (arrow).

oral form, called oral florid papillomatosis or Ackerman tumour; the giant condyloma of Buschke and Löwenstein, that affects the anogenital region; and lastly, ephitelioma cunniculatum, described by Aird et al in 1954, in the plantar region.^{2,4} Cuniculatum is Latin for "rabbit warren", referring to this tumor's many sinuses and keratin-filled crypts.⁵ Carcinoma cuniculatum was originally named epithelioma cuniculatum, which was believed to be restricted to the plantar surface of the foot. However, since its first description, it has been reported to affect other anatomic sites, such hands and mucous membranes.^{6,7}

The pathogenesis remains unknown, with theories proposing an association with human papillomavirus (HPV) infection, chronic inflammation and trauma. In the case of plantar injuries, the both oncogenic low and high-risk types of HPV have been reported, respectively HPV 6,11 and HPV 16,18.5 The relationship between oncogenesis of non-melanoma skin cancer and HPV viral warts is still controversial. An argument in favor of this pathogenesis is the increased prevalence of viral warts and squamous carcinoma in some conditions such as solid organ transplantation and epidermodysplasia verruciform.⁸ In both conditions, viral warts precede the onset of carcinoma.⁹ Another relevant factor is the higher prevalence of HPV in samples of squamous cell carcinomas (78%) when compared to basal cell carcinomas (36%) and even normal skin (32%).⁸ Nevertheless, the mere evidence of a viral infection is not enough to incur a malignant transformation, because most patients infected with HPV do not develop cancer. Cofactors are necessary.¹⁰

Carcinoma cuniculatum is more frequent in men, between the fifth and sixth decades of life. Clinically, it presents as a solitary exophytic, verrucous and painful tumor, that can ulcerate and drain a malodorous exudate. It has slow and progressive growth, with a tendency to local recurrence. In 90% of cases, the tumor is found on the feet, usually in the plantar region, mostly in the ball of the foot.^{11,12} Exceptionally, other locations have been described: hands, fingers, buttock, penis, knees, abdominal wall, intertriginous areas and mucous membranes (oral and nasal cavity, larynx, pharynx, esophagus).^{2,7}

Clinically and histologically, this tumor simulates a variety of benign skin lesions due to its indolent course and the presence of well--differentiated tumor cells. Therefore, early diagnosis is unusual.^{1,3} The differential diagnosis includes verruca vulgaris, reactive epidermal hyperplasia, eccrine poroma, actinomycosis, adnexal tumours, giant seborrhoeic keratosis, giant keratocanthoma, hyperkeratotic basal cell carcinoma and squamous cell carcinoma.^{3,5,13} Reports of injuries initially diagnosed as warts, with progressive growth despite topical treatment, are frequent in the literature, as in our patient.⁵ The delay in diagnosis allows the invasion to the underlying bones.¹ The median time to diagnosis was 13 years in one study and 16 years in another case series. So, lesions that do not respond to appropriate therapy should be biopsied.¹⁴

On pathological examination, carcinoma cuniculatum looks as a well-differentiated squamous cell carcinoma with low-grade cytological atypia and burrowing sinus tracts, often filled with keratinous debris, descending to the subcutaneous fat and sometimes infiltrating the bone.¹ The difficulty in histological diagnosis is because of the relatively benign-appearing columns of well-differentiated squamous epithelium with low mitotic activity and only slight cellular or nuclear atypia.¹¹ The superficial portions generally resemble a wart, as they present hyperkeratosis, parakeratosis and acanthosis.³ The invasion of deep tissues, sometimes confined to only a few foci in large samples, makes the diagnosis certain. Superficial biopsies may therefore result in misdiagnosis, being indispensable to obtain a large biopsy, including deep dermis and subcutaneous tissue.¹¹ In many reported cases, multiple biopsies were required. However, the correct diagnosis is often performed only by histological examination of the entire lesion after surgical excision, as in our case.³

The tumor rarely metastasizes, but is capable of a slow and progressive invasion of the deeper tissues, such as tendons and muscles, and may eventually reach the bone.¹ The incidence of infiltrating adjacent bone is documented at 5%–10%, while regional lymphatic ganglia metastasis may be found in 5% of cases.^{10,11} There is only one report of metastasis to lung.14 Patients with verrucous carcinoma generally have a favorable prognosis, with a 5-year survival rate of 75%.⁵

The current mainstay of treatment is surgical excision, with tumor--free margins of at least 5 mm.¹ Amputations are necessary when the tumor is too extensive or recur after multiple attempts of local excision.¹⁴ Radiological assessment with computed tomography is useful to evaluate the evidence of possible bone involvement, which can show early typical signs of an aggressive tumor, as radiolucent lesions with ill-defined margins and resorption of the adjacent cortical bone.¹⁵ Moh's technique, which allows total tumor removal with maximum preservation of normal tissue structure, has been successfully implemented in patients with carcinoma cuniculatum.¹⁴ Other conservative therapeutic approaches, as electrodesiccation, cryotherapy and laser ablation, are not always effective and often result in tumor recurrence.1 Oral retinoid is an effective alternative therapy for the treatment of multiple cutaneous verrucous carcinomas or inoperative lesions.¹⁶ Some authors recommend radiotherapy in inoperable or metastatic cases, whereas others affirm that it can lead to the anaplastic transformation of the carcinoma.^{2,10} Immunotherapy with ipilimumab or anti-PD-1 antibodies, such as nivolumab and pembrolizumab, may be a therapeutic alternative in the future.¹⁰ After treatment, patient follow-up is required, as recurrence has been reported despite clear histological resection margins.¹⁵

In conclusion, carcinoma cuniculatum is a well-differentiated squamous cell carcinoma with low intrinsic aggressive potential. However, it is often misdiagnosed and, like in the present patient, late diagnosis and inappropriate therapeutic approaches favor the invasion of the underlying bone, leading to a substantial morbidity. Early diagnosis depends on high clinical suspicion and adequate biopsy. Therefore, it is important to alert dermatologists to recognize and suspect this uncommon variant of squamous cell carcinoma.

Conflicts of Interest: The authors have no conflicts of interest to declare. Financing Support: This work has not received any contribution, grant or scholarship. Confidentiality of Data: The authors declare that they have followed the protocols of their work center on the publication of data from patients. Patient Consent: Consent for publication was obtained. Provenance and Peer Review: Not commissioned; externally peer reviewed.

Conflitos de Interesse: Os autores declaram a inexistência de conflitos de interesse na realização do presente trabalho. Fontes de Financiamento: Não existiram fontes externas de financiamento para a realização deste artigo. Confidencialidade dos Dados: Os autores declaram ter seguido os protocolos da sua instituição acerca da publicação dos dados de doentes. Consentimento: Consentimento do doente para publicação obtido. Proveniência e Revisão por Pares: Não comissionado; revisão externa por pares.

厄 ORCID

Guerra, IA: https://orcid.org/0000-0001-5578-3813 Porto, HLS: https://orcid.org/0000-0001-7746-6405 Vieira, MAHB: https://orcid.org/0000-0003-28929922 Castañon, MCMN: https://orcid.org/0000-0002-2995-1761

J Port Soc Dermatol Venereol 79(3) 2021 Carcinoma Cuniculatum with Bone Invasion Mimicking a Viral Wart; Isabela Alves Guerra, Hisabella Lorena Porto Simões, Marcella Amaral Horta Barbosa Vieira, Maria Christina Marques Nogueira Castañon

Corresponding Author: Isabela Alves Guerra

Address: Department of Dermatology of the Federal University of Juiz de Fora Teaching Hospital (HU-UFJF)

Av. Eugênio do Nascimento, S/N – Juiz de Fora – CEP 36035-390 – Minas Gerais, Brazil

E-mail: isabelaguerra90@gmail.com

@ Author(s) (or their employer(s)) 2021 SPDV Journal. Re-use permitted under CC BY-NC. No commercial re-use.

© Autor (es) (ou seu (s) empregador (es)) 2021 Revista SPDV. Reutilização permitida de acordo com CC BY-NC. Nenhuma reutilização comercial.

REFERENCES

- Arisi M, Zane C, Edu I, Battocchio S, Petrilli G, Calzavara-Pinton PG. Carcinoma Cuniculatum of the Foot Invading the Bone Mimicking a Pseudo-Epitheliomatous Reaction to an Acute Osteomyelitis. Dermatol Ther. 2016;6:95-9.
- Feldmann R, Wruhs M, Peinhaupt T, Stella A, Breier F, Steiner A. Carcinoma Cuniculatum of the Right Thenar Region with Bone Involvement and Lymph Node Metastases. Case Rep Dermatol. 2017;9:225-230.
- Lee HM, Kim YS, Kim JP, Lee JI, Uhm KS. An Unusual Presentation of Verrucous Carcinoma of the Foot with Bone Invasion. J Am Podiatr Med Assoc. 2016;106:427-429.
- Vlahovic TC, Klimaz TL, Piemontese MK, Zinszer KM. Plantar verrucous carcinoma: an unusual case of bone invasion and osteomyelitis. Adv Skin Wound Care. 2009;22:554-6.
- 5. Ray R, Bhagat A, Vasudevan B, Sridhar J, Madan R, Ray M. A Rare Case of Plantar Epithelioma

Cuniculatum Arising from a Wart. Indian J Dermatol. 2015;60:485-7.

- Fonseca FP, Pontes HA, Pontes FS, et al. Oral carcinoma cuniculatum: two cases illustrative of a diagnostic challenge. Oral Surg Oral Med Oral Pathol Oral Radiol. 2013;116:457-63.
- Barreto JE, Velazquez EF, Ayala E, Torres J, Cubilla AL. Carcinoma cuniculatum: a distinctive variant of penile squamous cell carcinoma: report of 7 cases. Am J Surg Pathol. 2007;31:71-5.
- Bouwes Bavinck JN, Feltkamp M, Struijk L, ter Schegget J. Human papillomavirus infection and skin cancer risk in organ transplant recipients. J Investig Dermatol Symp Proc. 2001;6:207-11.
- Herold M, Nielson C, Longo MI. Isotretinoin and candida immunotherapy for recalcitrant warts in solid organ transplant recipients. Dermatol Ther. 2019;32:e12803.
- Patraşcu V, Geoloaica LG, Ciurea RN. Acral Verrucous Carcinoma. Curr Health Sci J. 2019;45:235-40.
- Gertler R, Werber KD. Management of verrucous carcinoma of the hand: a case report. Int J Dermatol. 2009;48:1233-5.
- Arefi M, Philipone E, Caprioli R, Haight J, Richardson H, Sheng Chen. A case of verrucous carcinoma (epithelioma cuniculatum) of the heel mimicking infected epidermal cyst and gout. Foot Ankle Spec. 2008;1:297-9.
- Halpern J, Harris S, Suarez V, Jeyaratnam R, Smith AG. Epithelioma cuniculatum: A case report. Foot Ankle Surg. 2009;15:114-6.
- Suen K, Wijeratne S, Patrikios J. An unusual case of bilateral verrucous carcinoma of the foot (epithelioma cuniculatum). J Surg Case Rep. 2012;2012:rjs020.
- di Meo N, Stinco G, Nan K, Degrassi F, Cova MA, Trevisan G. Carcinoma Cuniculatum: Usefulness of Radiological Assessment. Indian J Dermatol. 2016;61:123.
- Kuan YZ, Hsu HC, Kuo TT, Huang YH, Ho HC. Multiple verrucous carcinomas treated with acitretin. J Am Acad Dermatol. 2007;56:S29-32.